Study of Clinicoradiological Profile in Posterior Reversible Encephalopathy Syndrome: An Experience from North India

Gourav Goyal¹⁰, Jitesh Jeswani²⁰

ABSTRACT

Background: Posterior reversible encephalopathy syndrome (PRES) is a reversible condition. The Main pathological feature is vasogenic cerebral edema with predominant involvement of posterior part of the cerebrum. Clinical symptoms range from headache, seizure, and vision loss. We evaluated the clinicoradiological features of patients with PRES and their clinical outcome.

Materials and methods: A retrospective study with 30 cases from January 2014 to May 2017.

Results: Of thirty patients, 18 were females and twelve patients were male. The Mean age of the patients was 38.6 years. The most common presentation was seizure (66.6%) followed by altered mental status (53.3%) and headache (40%). The Main comorbid illnesses in our study were renal disease (36.7%), hypertension (23.3%), eclampsia, and postpartum sepsis (26.7%). The Most common site was the occipito-parietal region in the magnetic resonance imaging brain (66%). Atypical presentation involved the temporal lobe (16%), basal ganglia (6%), and microhemorrhage (6%). The Outcome was good with 20% mortalities.

Conclusion: PRES is a reversible condition and has a good outcome in most patients. In our study, seizure was the most common presentation and renal disease is the most common comorbid illness.

Keywords: Hypertension, Neuroimaging, Outcome, PRES.

Indian Journal of Critical Care Medicine (2022): 10.5005/jp-journals-10071-24172

INTRODUCTION

First described by Hinchey et al. in 1996, posterior reversible encephalopathy syndrome (PRES) is a clinicoradiological syndrome, characterized by headache, visual disturbances, seizures, altered mental status, and occasional focal neurological deficit. In radiological imaging, abnormalities are seen in the posterior region of both cerebral hemispheres.¹ Though the pathophysiology of PRES is not clearly understood, but vasogenic edema secondary to disruption of blood-brain barrier is characteristic of it. There is no specific age group for this condition, but most of the cases occur in the third to fifth decade of life, with predominance in females. Eclampsia is the main comorbidity in PRES.²⁻⁵ Other major comorbidities involved are hypertension (HTN), renal diseases, organ transplantation, autoimmune diseases (systemic lupus erythromatosis and scleroderma), electrolyte imbalance, sepsis, and thrombotic thrombocytopenic purpura-hemolytic uremic syndrome (TTP-HUS). The outcome of PRES is good with complete recovery in most of the patients in a period ranging from days to months.⁶⁻⁹ Several studies were conducted in India on PRES but it has not been extensively studied. The aim of this study was to evaluate the demographics and clinicoradiological profile of patients with PRES and to predict outcome in terms of survival or mortality.

MATERIALS AND METHODS

A retrospective study was performed in a single center over a period from January 2014 to May 2017. Data was retrieved from the medical records department. Medical records and neuroimages of cases were studied, evaluated, and analyzed to bring out clinical features, etiological factors, imaging findings, and their outcomes. Magnetic resonance imaging (MRI) was prerequisite for inclusion in the study. Patients with clinical and imaging features suggestive of PRES were included. Total number of included patients was 30.

¹Department of Neurology, Mahatma Gandhi Medical College and Hospital, Jaipur, Rajasthan, India

²Department of Nephrology, Mahatma Gandhi Medical College and Hospital, Jaipur, Rajasthan, India

Corresponding Author: Gourav Goyal, Department of Neurology, Mahatma Gandhi Medical College and Hospital, Jaipur, Rajasthan, India, Phone: +91 8387867414, e-mail: drgauravjaipur@gmail.com

How to cite this article: Goyal G, Jeswani J. Study of Clinicoradiological Profile in Posterior Reversible Encephalopathy Syndrome: An Experience from North India. Indian J Crit Care Med 2022;26(4):503–507.

Source of support: Nil Conflict of interest: None

Twelve were males and 18 were females. Medical records of all included patients were reviewed. Clinical history and neurological examination at the time of presentation were noted. In addition, clinical information regarding concurrent medical illnesses, immunosuppressive therapy, and other medications was extracted. Laboratory parameters including complete blood count and biochemical parameters such as renal function test, electrolytes, and liver function test were also reviewed. All MRI findings were reviewed. Institutional ethical committee (IEC) approval was taken for the study. Imaging findings were analyzed, including the distribution of lesions, predominant lobe involvement, and presence of restricted diffusion and microhemorrhages. Predictors of outcome were also analyzed.

Statistical Analysis

Numeric values were analyzed as the mean \pm standard deviation (SD). Variables of demographic, clinical and radiological parameters among patients with PRESS were shown with numerical variables

[©] The Author(s). 2022 Open Access This article is distributed under the terms of the Creative Commons Attribution 4.0 International License (https://creativecommons. org/licenses/by-nc/4.0/), which permits unrestricted use, distribution, and non-commercial reproduction in any medium, provided you give appropriate credit to the original author(s) and the source, provide a link to the Creative Commons license, and indicate if changes were made. The Creative Commons Public Domain Dedication waiver (http://creativecommons.org/publicdomain/zero/1.0/) applies to the data made available in this article, unless otherwise stated.

and percentage. Demographic and clinical variables of patients with PRESS with or without survival were compared by using Chi-square contingency analysis to explore the statistically significant difference in predicting outcome. *p*-value of less than 0.05 was considered statistically significant. The epi info-7 statistical software was used for analysis.

Result

The total number of cases was 30. Eighteen cases were females and 12 were males. At the time of presentation, mean age was 38.6 years (range from 13 to 60 years). Main comorbid illnesses associated were renal disease (36.7%), hypertension (23.3%), eclampsia, and postpartum sepsis (26.7%).

Clinical Features

The most common clinical presentation was seizure (66.6%). Most of the seizures were secondary generalized seizure (80%) and only two cases had focal seizure (20%). Other clinical presentations were altered mental status (53.3%), followed by headache (40%), and nausea and vomiting (16.6%). Four patients had postpartum sepsis and two had postpartum sepsis along with eclampsia. Visual symptoms were seen in 20% of the patients. Quadriparesis and hemiparesis were observed in 13.3% of the patients. Of four patients (13.3%), two had guadriparesis and the rest two had hemiparesis. One patient with guadriparesis expired. Other one was dependent for daily activities at the time of discharge. Two patients with hemiparesis were recovered at the time of hospital discharge over a period of 1 week. Mean BP of each patient was calculated, two third of them had hypertension. More than onethird of the patients had main comorbid illness in the kidney. One patient had Guillain-Barre syndrome at admission, developed PRES secondary to hypertension because of dysautonomia. The Outcome was generally favorable with a complete recovery in 80% of the cases. Baseline and demographics characteristics of the patients have been tabulated in Table 1. Clinical and etiological characteristics of the individual patient have been shown in Table 2. Demographic and clinical variables of patients with PRESS with and without survival were compared. No significant difference was noted between both the groups (Table 3).

Neuroimaging

MRI is the key modality of the diagnosis of PRES. It has characteristic hypointense lesions on T1 imaging and hyperintense on T2 and FLAIR images. Most common site was the occipital-parietal lobe (66%) followed by the frontal lobe (46%). Cerebellum was involved in 26% of the patients. Atypical presentations involved temporal lobe (16%), corpus callosum (16%), brainstem (10%), thalamus (6%), and basal ganglia (6%). Least common involvement was seen in internal capsule (4%). Infarct and microhemorrhages were present in 16% of the patients (8% in each). Radiological findings have been tabulated in Table 4. Reversibility of neuroimaging findings has been shown in Figure 1.

DISCUSSION

Posterior reversible encephalopathy syndrome (PRES) is characterized clinically by headache, seizures, visual impairments, and altered mental status. Neuroimaging by MRI is the corner stone of the diagnosis. Main imaging findings are presence of bilateral and symmetric vasogenic cerebral edema, typically seen in subcortical regions of occipital and parietal lobes. Early The pathophysiology of PRES is still unclear. Various theories have been postulated. According to the most widely accepted theory, a rapid rise in blood pressure leads to a breakdown in the cerebral autoregulation, particularly in the posterior cerebral region that lacks sympathetic innervation relatively. Hyperperfusion of the brain leads to protein and fluid extravasation, resulting in focal vasogenic edema.^{1,10} An alternative theory emphasizes endothelial dysfunction, which is important in pre-eclampsia, eclampsia, and sepsis. A third theory was also postulated with emphasis on vasospasm. Vasospasm-induced ischemia may be responsible for focal neurological deficit.

Early recognition and timely intervention are important in PRES. Timely institution of therapy includes gradual blood pressure control and withdrawal of potentially offending agents, resulting in early reversal of condition and prevention of long-term clinical sequel. If this condition does not reverse in time, secondary complications, such as status epilepticus, intracranial hemorrhage, and massive ischemic infarction, can cause substantial morbidity and mortality.¹¹

In the present study, more than half of the patients were female (60%). This finding is similar to a study by Fugate et al. that showed involvement of 65% of females.¹ In the present study, the mean age of onset is 38.6 years, which is comparable with other studies.⁴

The most common clinical presentation is seizure (66%). Other presentations are altered mental status (53%), followed by

| Variables | Number of patients | Percentage |
|-------------------------------------|--------------------|------------|
| Demographics | | |
| Males | 12 | 40 |
| Females | 18 | 60 |
| Mean age | 38.6 years | |
| Clinical profile | | |
| Seizure | 20 | 66.6 |
| Altered mental status | 16 | 53.3 |
| Headache | 12 | 40 |
| Vomiting | 5 | 16.6 |
| Fever | 5 | 16.6 |
| Visual impairments | 6 | 20 |
| Quadriperesis and hemiperesis | 4 | 13.3 |
| Etiology | | |
| Postpartum sepsis | 4 | 13.3 |
| Eclampsia | 2 | 6.7 |
| Postpartum sepsis with Eclampsia | 2 | 6.7 |
| Hypertension | 7 | 23.3 |
| Renal diseases | 11 | 36.7 |
| SLE | 1 | 3.3 |
| Sjögren's syndrome' | 1 | 3.3 |
| Poly-trauma | 1 | 3.3 |
| Cardiac disease | 1 | 3.3 |
| Outcome | | |
| Recovered | 24 | 80 |
| Death | 6 | 20 |



| Patient gender/age | Clinical features | Blood pressure (MAP) mm/Hg | Comorbidities | Outcome |
|-----------------------|--|-------------------------------|---|-----------|
| M/60 | Altered mental state (irrelevant talk, confusion), oliguria | 170/110 | Acute renal failure, hypertension | Recovered |
| M/20 | Headache, seizure, vomiting | 166/108 | Nephrotic syndrome with hypertension | Recovered |
| M/17 | Headache, blurred vision, altered mental state | 160/100 | Hypertension with unilateral shrunken kidney | Recovered |
| F/30 | Seizure, fever with chills and altered mental state | 144/98 | Postpartum septicemia | Recovered |
| F/40 | Backache and quadriparesis | 150/100 | Guillain-Barre syndrome with hypertension | Recovered |
| F/22 | Fever with chills, seizure and altered medical state | 140/96 | Postpartum septicemia | Recovered |
| M/42 | Chest pain, left shoulder pain, altered mental state (confusion) | 100/60 | Ascending aortic aneurysm with severe AR | Recovered |
| F/22 | Fever with chills, altered mental state | 116/80 | Postpartum sepsis with acute renal failure | Recovered |
| F/30 | Hemiparesis, altered mental state | 110/68 | RTA with poly-trauma | Recovered |
| F/28 | Seizure, fever with chills, altered mental state | 150/90 | Lupus nephritis with hypothyroidism with chronic renal failure with postpartum sepsis | Recovered |
| M/20 | Seizure, vomiting | 156/100 | Nephrotic syndrome with MPGN | Recovered |
| F/13 | Seizure | 120/70 | PIGN, C3 nephropathy | Recovered |
| F/22 | Seizure, altered mental state | 160/100 | Eclampsia with intrauterine death with postpartum sepsis with AKI with HELLP | Recovered |
| M/18 | Fever with chills, vomiting, pain abdo- men, seizure | 110/70 | Malaria with acute renal failure with thrombotic thrombocytopenic purpurs-hemolytic uremic syndrome (TTP-HUS) | Recovered |
| F/52 | Seizure, Involuntary movement, drowsy | 138/84 | Chronic renal failure (stage V) with anemia with uremic encephalopathy | Expired |
| F/30 | Vomiting, seizure, headache | 118/64 | Postpartum sepsis with acute renal failure | Expired |
| M/32 | Seizures, headache | 170/110 | Hypertension with coronary artery disease | Recovered |
| M/28 | Altered mental status | 190/100 | Hypertension, acute febrile illness | Recovered |
| F/19 | Quadriparesis | 140/80 | Sjögren's syndrome | Expired |
| F/22 | Seizures, altered mental status | 140/80 | Postpartum sepsis with eclampsia | Expired |
| M/21 | Seizures, headache | 190/120 | Hypertension | Recovered |
| M/24 | Seizures, headache and vomiting | 180/110 | Chronic renal failure (stage V), hypertension | Recovered |
| F/30 | Hemiparesis, headache | 170/110 | Eclampsia | Recovered |
| M/32 | Seizures, altered mental status, headache | 160/110 | Hypertension, acute febrile illness | Recovered |
| F/19 | Seizures, headache | 190/100 | Eclampsia | Recovered |
| F/21 | Seizures, altered mental status | 190/120 | IgA nephropathy/chronic renal failure, hypertension | Expired |
| M/32 | Seizures, headache | 190/100 | Chronic renal failure (stage V), hypertension | Expired |
| M/28 | Visual impairment altered sensorium | 206/110 | IgA nephropathy/chronic renal failure, hypertension | Recovered |
| F/30 | Headache, altered sensorium | 180/130 | Chronic renal failure (stage V), hypertension | Recovered |
| F/32 | Headache, altered mental status | 200/110 | Obstructive uropathy, chronic renal failure | Recovered |
| F/35 | Seizures, headache | 170/140 | Hypertension with unilateral shrunken kidney | Recovered |

| Table 2: Clinical and etiological characteristics of the individual patient |
|---|
|---|

headache (40%). These findings are comparable with other studies in literature.¹

In a study by Pedraza et al., PRES was most commonly reported with hypertension, preeclampsia and eclampsia, and HELLP syndrome.¹² In the present series, the most common etiologies are underlying kidney disease and eclampsia and postpartum sepsis. In a recently published series from India, the commonest cause of PRES was eclampsia (36.4%). Other common causes were chronic kidney disease and hypertension (22.7% each).⁵ Similar results were also shown in other studies.^{2–4} In contrary, some studies have

shown drugs-toxins and autoimmune disorders as more common underlying etiologies.^{13–15} The difference in underlying etiologies of PRES is likely to be related to differences in patient profile of various centers.

In this study, the commonest site of involvement is the occipital-parietal lobe (66%) followed by the frontal lobe (46%) in neuroimaging. Comparable findings have been reported in literature.1,15

The Outcome of PRES is determined by the underlying etiology. Death has been reported in 15-19% of cases with PRES in the

505

Table 3: Predictors of outcome

| Variables | Survived | Expired | Chi-squre value | Likelihood ratio | p value |
|-----------------------|---------------------|---------------------|-----------------|------------------|---------|
| Age | 27.8 <u>+</u> 9.8 | 29.3 <u>+</u> 12.3 | _ | _ | 0.83 |
| Female | 13 | 5 | 1.95 | 2.14 | 0.16 |
| SBP (at presentation) | 158.3 <u>+</u> 29.3 | 152.7 <u>+</u> 30.1 | — | — | 0.27 |
| DBP (at presentation) | 100.0 <u>+</u> 18.9 | 88.0 <u>+</u> 19.4 | — | — | 0.21 |
| Altered sensorium | 14 | 3 | 0.07 | 0.07 | 0.79 |
| Seizure | 14 | 5 | 1.52 | 1.68 | 0.22 |
| Focal deficit | 3 | 1 | 0.09 | 0.09 | 0.76 |
| CKD | 5 | 3 | 2.27 | 2.07 | 0.13 |
| Hypertension | 14 | 2 | 0.99 | 1.01 | 0.32 |
| Postpartum sepsis | 5 | 2 | 0.49 | 0.46 | 0.48 |
| Eclampsia | 3 | 1 | 0.09 | 0.09 | 0.76 |
| Autoimmune disorder | 6 | 2 | 0.22 | 0.21 | 0.64 |

SBP, systolic blood pressure; DBP, diastolic blood pressure; CKD, chronic kidney disease

Table 4: Radiological findings of the patients

| Lesion distributed | Number | % |
|-------------------------|--------|----|
| Parieto-occipital lobes | 20 | 66 |
| Frontal lobe | 14 | 46 |
| Cerebellum | 8 | 26 |
| Temporal lobe | 5 | 16 |
| Corpus callosum | 4 | 16 |
| Brainstem | 3 | 10 |
| Thalamus | 2 | 6 |
| Basal ganglia | 2 | 6 |
| Infarct | 2 | 6 |
| Microhemorrhage | 2 | 6 |
| Internal capsule | 1 | 3 |

literature.^{16–19} In a recent retrospective study, 36% out of 100 PRES patients had poor neurological outcome at the time of hospital discharge.²⁰ Modified Rankin scale score between 2 and 6 was categorized as poor outcome. Singer et al. found 19% mortality rate in their cohort. In our series, mortality is 20%. All patients in the present study were admitted to a critical care setting. Comparatively high mortality in our series can be explained by underlying condition. Two out of six succumbed patients had associated postpartum sepsis and three had underling chronic kidney disease. There was no significant difference among demographic and clinical variables among patients with PRESS with and without survival. The cause may be the small sample size in the present study.

It is probably the largest cohort of PRES patients from the North India. Other strength of the study is the inclusion of the critically ill patients. It emphasizes the role of underlying etiology in outcome of the PRES.

This study has a few limitations. The major limitation is its retrospective nature. It shares all the limitations of a retrospective study. Single-center study is the other limitation. It may cause case selection bias. The transplant and chemotherapy patient population are under-represented in the present study. The present study lacks long-term follow-up of the PRES patients. Analysis by a single radiologist may also cause bias in the interpretation of the neuroimaging findings.

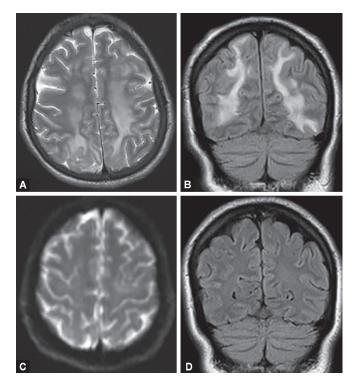

Figs 1A to D: (A) Hyperintense signal intensity in bilateral frontal and parietal regions in axial T2 weighted image; (B) Coronal FLAIR image showed deep white matter hyperintensities in bilateral parietal and occipital region; (C) Diffusion weighted image showed no evidence of diffusion restriction; (D) Follow-up FLAIR scan showed reversal of all abnormalities

CONCLUSION

Variability of clinical presentations makes the PRES a challenging condition. A high index of clinical suspicion is the key for timely diagnosis of PRES. Literature on outcome and mortality in PRES is scarce. In our study, acute hypertension, preeclampsia-eclampsia, and sepsis were associated with PRES as reported in the literature. The overall outcome for survival and functional independence is better in PRES compared to other neurological conditions.



ACKNOWLEDGMENT

Authors would like to thank Dr Rekha Gupta for her guidance.

ORCID

Gourav Goyal Inters://orcid.org/0000-0001-7537-5972 Jitesh Jeswani Inters://orcid.org/0000-0001-9016-6941

REFERENCES

- Fugate JE, Claassen DO, Cloft HJ, Kallmes DF, Kozak OS, Rabinstein AA. Posterior reversible encephalopathy syndrome: associated clinical and radiologic findings. Mayo Clin Proc 2010;85(5):427–432. DOI: 10.4065/mcp.2009.0590.
- Karuppannasamy D, Vikrant K, Raghuram A, Kumaar TM. Cortical visual loss in posterior reversible encephalopathy syndrome in late postpartum eclampsia: case series. Indian J Ophthalmol 2014;62(5):635–638. DOI: 10.4103/0301-4738.133525.
- McKinney AM, Sarikaya B, Gustafson C, Truwit CL. Detection of microhemorrhage in posterior reversible encephalopathy syndrome using susceptibility-weighted imaging. AJNR Am J Neuroradiol 2012;33(5):896–903. DOI: 10.3174/ajnr.A2886.
- Patil VC, Agrwal V, Rajput A, Garg R, Kshirsagar K, Chaudhari V. Clinical profile and outcome of posterior reversible encephalopathy syndrome (PRES). Ann Trop Med Public Health 2015;8:105–112. DOI:10.4103/1755-6783.162354.
- Bansal S, Bansal R, Goyal MK, Takkar A, Singh R, Singh P, et al. Clinical, etiological and imaging profile of posterior reversible encephalopathy syndrome: a prospective and follow-up study. Ann Indian Acad Neurol 2020;23(2):182–188. DOI: 10.4103/aian.AIAN_379_18.
- Hauser RA, Lacey DM, Knight MR. Hypertensive encephalopathy. Magnetic resonance imaging demonstration of reversible cortical and white matter lesions. Arch Neurol 1988;45(10):1078–1083. DOI: 10.1001/archneur.1988.00520340032007.
- 7. Raroque HG Jr, Orrison WW, Rosenberg GA. Neurologic involvement in toxemia of pregnancy: reversible MRI lesions. Neurology 1990;40(1):167–169. DOI: 10.1212/wnl.40.1.167.
- Bartynski WS, Boardman JF, Zeigler ZR, Shadduck RK, Lister J. Posterior reversible encephalopathy syndrome in infection, sepsis, and shock. AJNR Am J Neuroradiol 2006;27(10):2179–2190. PMID: 17110690.

- 9. Kur JK, Esdaile JM. Posterior reversible encephalopathy syndrome–an underrecognized manifestation of systemic lupus erythematosus. J Rheumatol 2006;33(11):2178–2183. PMID: 16960925.
- Primavera A, Audenino D, Mavilio N, Cocito L. Reversible posterior leucoencephalopathy syndrome in systemic lupus and vasculitis. Ann Rheum Dis 2001;60(5):534–537. DOI: 10.1136/ard.60.5.534.
- Schwartz RB. A reversible posterior leukoencephalopathy syndrome. N Engl J Med 1996;334(26):1743. DOI: 10.1056/ NEJM199606273342613.
- 12. Pedraza R, Marik PE, Varon J. Posterior reversible encephalopathy syndrome: a review. Crit Care Shock 2009;12(4):135–143.
- Hinchey J, Chaves C, Appignani B, Breen J, Pao L, Wang A, et al. A reversible posterior leukoencephalopathy syndrome. N Engl J Med 1996;334(8):494–500. DOI: 10.1056/NEJM199602223340803.
- Lee SY, Dinesh SK, Thomas J. Hypertension-induced reversible posterior leukoencephalopathy syndrome causing obstructive hydrocephalus. J Clin Neurosci 2008;15(4):457–459. DOI: 10.1016/ j.jocn.2006.12.019.
- McKinney AM, Short J, Truwit CL, McKinney ZJ, Kozak OS, SantaCruz KS, et al. Posterior reversible encephalopathy syndrome: Incidence of atypical regions of involvement and imaging findings. AJR Am J Roentgenol 2007;189(4):904–912. DOI: 10.2214/ AJR.07.2024.
- Singer S, Grommes C, Reiner AS, Rosenblum MK, DeAngelis LM. Posterior reversible encephalopathy syndrome in patients with cancer. Oncologist 2015;20(7):806–811. DOI: 10.1634/ theoncologist.2014-0149.
- Tambasco N, Mastrodicasa E, Salvatori C, Mancini G, Romoli M, Caniglia M, et al. Prognostic factors in children with PRES and hematologic diseases. Acta Neurol Scand 2016;134(6):474–483. DOI: 10.1111/ane.12570.
- Lee VH, Wijdicks EF, Manno EM, Rabinstein AA. Clinical spectrum of reversible posterior leukoencephalopathy syndrome. Arch Neurol 2008;65(2):205–210. DOI: 10.1001/archneurol.2007.46.
- Burnett MM, Hess CP, Roberts JP, Bass NM, Douglas VC, Josephson SA. Presentation of reversible posterior leukoencephalopathy syndrome in patients on calcineurin inhibitors. Clin Neurol Neurosurg 2010;112(10):886–889. DOI: 10.1016/j.clineuro.2010.07.023.
- Hinduja A, Habetz K, Raina S, Ramakrishnaiah R, Fitzgerald RT. Predictors of poor outcome in patients with posterior reversible encephalopathy syndrome. Int J Neurosci 2017;127(2):1–10. DOI: 10.3109/00207454.2016.1152966.