Abbreviated Key Title: Sch J Agric Vet Sci ISSN 2348–8883 (Print) | ISSN 2348–1854 (Online) Journal homepage: <u>https://saspublishers.com/sjavs/</u>

# The Surgical Treatment of an Ectopic Ureter in a Dog

Manaporn Kosornsri<sup>1</sup>, Warattha Boontuboon<sup>1</sup>, Ratikorn Bootcha<sup>1</sup>, Soontaree Petchdee<sup>2\*</sup>

<sup>1</sup>Kasetsart University Veterinary Teaching Hospital, Faculty of Veterinary Medicine, Kasetsart University, Kamphaeng Saen, Nakorn Pathom, Thailand
<sup>2</sup>Department of Large Animal and Wildlife Clinical Science, Faculty of Veterinary Medicine, Kasetsart University, Kamphaeng Saen Nakorn Pathom, Thailand

**DOI:** <u>10.36347/sjavs.2020.v07i11.002</u>

| **Received:** 24.10.2020 | **Accepted:** 05.11.2020 | **Published:** 20.11.2020

\*Corresponding author: Soontaree Petchdee

#### Abstract

**Review Article** 

An ectopic ureter is a very rare congenital defect in dogs with few cases reported in the literature. In this study, we reported an eight-month-old dog presenting with urinary incontinence and perivalvar dermatitis, her clinical sign was complicated by left kidney hydronephrosis. The ultrasonography and the intravenous pyelogram (I.V.P.) imaging revealed a diagnosis of the ectopic insertion of the ureter into the vagina. The dog underwent the neoureterostomies, a surgical approach was successfully used to treat the congenital ectopic ureter in this case. In conclusion, surgical repair is an effective treatment and provides an excellent outcome for dogs with a congenital ureter defect. This surgical technique can resolve urinary incontinence and can use as a treatment option to prevent further urinary bladder infection and to reduce the complications of renal tissue-damaging from the ectopic ureter.

Keywords: Congenital, ectopic ureter, dog, surgical treatment.

Copyright © 2020 The Author(s): This is an open-access article distributed under the terms of the Creative Commons Attribution 4.0 International License (CC BY-NC 4.0) which permits unrestricted use, distribution, and reproduction in any medium for non-commercial use provided the original author and source are credited.

# **INTRODUCTION**

The ureter anomaly is one of the rarest congenital defect of the urogenital system encountered in dogs and cats [1, 2]. An ectopic ureter is an abnormal development of one or both ureters into an ectopic area that causes urinary incontinence and infection [3]. Previous studies have reported that the congenital ectopic ureter's overall incidence in dogs was 0.016%, with a significant female predominance [4]. The cause of an ectopic ureter has been contributed to an embryological error in the development of the tract, and the ureters connect to the vagina or uterus instead of connecting to the urinary bladder. Ectopic ureter is classified as extramural, and intramural ureter bypasses the urinary bladder with no attachment. The ectopic ureter is normally finding with specific clinical signs such as urinary incontinence and urinary bladder infection [5]. Patients with severe clinical signs, such as chronic kidney failure, tend to undergo surgical repair. However, surgical treatment is expensive and often unsuccessful [6-9].

# **CASE DESCRIPTION**

The dog presented with a history of perivulvar dermatitis, urine incontinence, and no traumatic incident was reported. The dog was evaluated by abdominal radiography and ultrasonography. No abnormality urine has been detected on the urinalysis. Abdominal ultrasonography showed intramural of the ureter. Intravenous pyelogram demonstrated the left ureter was inserted into the neck of the urinary bladder. The dog underwent the surgical treatment to repair the ectopic ureter with absorbable suture, and neoureterostomy was performed to correct the defect. The dog showed improvement in clinical symptoms after surgical treatment, and urinalysis revealed the improvement of the urinary incontinence sign.

# LABORATORY INVESTIGATIONS

Blood samples were collected and submitted for routine hematological and biochemical investigations. Urine was collected by cystocentesis, and the specific gravity was measure using a refractometer. The hematology, blood chemistry and urinalysis results are showed in Table 1 and 2, respectively.

Table 1. Signalment hemotologie	al and communication	nonomotone hotone and often cuncical nonain
Table-1: Signannent, nematologic	ai, and serum piochemical	parameters before and after surgical repair

Parameter	Before	-	After	Reference value
	13/02/2019	28/03/2019	7/04/2019	
Age	9 months			-
Gender	Female			-
Breed	Pomeranian			-
WBC $(x10^3/uL)$	14.26	12.53	8.63	6-17
RBC $(x10^{6}/uL)$	6.50	5.43	5.63	5-10
HGB (gm%)	15.00	12.60	13.10	12-18
PCV (%)	47.00	40.50	41.70	30-35
Band neutrophil (x10 <sup>3</sup> /uL)				0-0.3
Segmented neutrophil ( $x10^{3}/uL$ )	72.00	65.00	65.00	2.5-11.5
Lymphocyte ( $x10^{3}/uL$ )	21.00	24.00	65.00	1.5-4.8
Monocyte ( $x10^3/uL$ )	7.00	8.00	3.00	1.5-13.5
Eosinophil (x10 <sup>3</sup> /uL)		3.00	1.00	1.0-12.5
Basophil(x10 <sup>3</sup> /uL)				
BUN (mg%)	20.40	25.00	15.60	15-34
Creatinine (mg%)	0.80	0.95	0.85	<1.8
ALT (U/L)	26	-	-	28-76

 Table-2: Urinalysis (perform by cystocentesis) parameters before and after surgical repair

Parameter Before		After		
	28/03/2019	7/04/2019		
Color	Light yellow	Light yellow		
Transparency	Clear	Clear		
Sp.Gr.	1.040	1.008		
WBC	3+	2+		
Nitrite	+	-		
pH	7	6		
Protein	+	-		
Glucose	Normal	Normal		
Ketone	-	-		
Urobilirubinogen	-	-		
Bilirubin	-	-		
Hb/Blood	4+	2+		
RBC	-	-		
CRYSTALS	Calcium oxalate monohydrate 10/hpf	Calcium oxalate monohydrate 1/hpf		
CELLS	Bacterial +	Bacterial +		
	RBC 100/hpf	RBC 20/hpf		
	WBC 300/hpf	WBC 1/hpf		
		Transitional cell 1/hpf		

### **Intravenous Pyelogram**

Contrast radiography using intravenous pyelogram can use to support the diagnosis of ectopic ureter. The radiographic image such as the dilated,

massive enlarged and tortuous ureter is noted to bypass urinary bladder was observed. The dog was subjected to contrast radiographic image evaluation as shown in Figure-1.

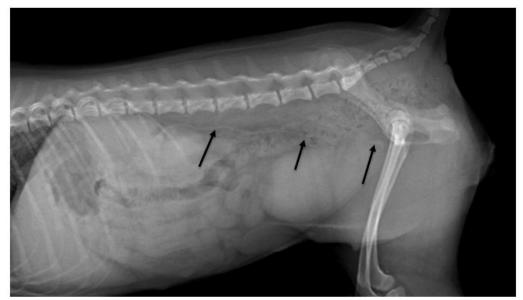

Fig-1: Lateral radiograph of intravenous pyelogram, the image is taken early after the iodine contrast administration, the arrows identified contrast opacified of the ectopic ureter that bypasses the urinary bladder

#### **Abdominal Ultrasonography**

The patient underwent an abdominal ultrasonography by using a General Electric ultrasound system to check the ureter. The measurement was performed in a sagittal view in a lateral recumbent position with no sedation. Ultrasonography was evaluated before and after surgical repair by one skillful sonographer. Ultrasonographic images were captured and stored for offline analysis. The ultrasonography finding showed the enlarged ureter that is identified at the dorsal of urinary bladder (Figure-2).

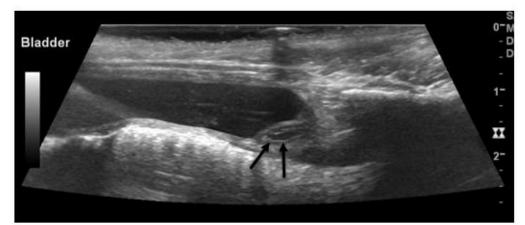

Fig-2: The ultrasonography finding show the image of the ectopic left ureter passing along the dorsal aspect of the bladder neck towards the pelvis. The dilation of the ureter can be seen as a thin-walled oval structure with anechoic content lying at the trigone (arrow)

#### **Surgical Treatment**

Dog was pre-medicated with fentanyl (50 mcg/kg), and then followed by alfaxalone (1 mg/kg) for induction. The anesthesia was maintained by isoflurane with 2-5% concentration. А limb lead electrocardiogram was used to determine the cardiac rhythm. Surgical repair was done by double ligating the ectopic ureter and transected at its insertion. The defected ureter was corrected with neoureterostomy to reimplant the ureter into the bladder at the trigone region. After the ureter defect correction, the skin was sutured with surgical nylon and the Foley urethral catheter was placed.

#### Evaluation

Patients showed incontinent urine and hematuria after surgical repair. The hematological examination in the dog revealed mild anemia with normal packed cell volume (PCV) and platelet count, an increased number of white blood cells characterized by leukocytosis. The biochemical blood profiles were normal, as shown in Table 1. After surgical repair, the new orifice's urine flow was seen, and the urethral catheter was removed 48 hours post-operatively. The dog was observed to void normally with occasionally dribbling. Evaluations, such as a urinalysis, were performed to evaluate the infection. At 2-82 months of post-operation, the dog has reported urinary

© 2020 Scholars Journal of Agriculture and Veterinary Sciences | Published by SAS Publishers, India

incontinence improvement compared to before the operation.

#### **DISCUSSION**

The diagnosis of the congenital ectopic ureter is based on radiographic and ultrasonography findings [8]. Contrast radiography has been diagnosed with the ectopic ureter, and ultrasonography images have also been used to confirm this study's diagnosis. Hydronephrosis and distended ureter are commonly seen in the ectopic ureter. This might cause by chronic pyelonephritis, urine outflow obstruction or primary lack of ureteral peristalsis. [10] After diagnosis, a surgical treatment protocol was designed to repair the defect and to prevent further complications. The surgical repair is a proper therapeutic approach for ectopic ureter in this present study. In general, ectopic ureter therapy requires a surgical correction, which should be performed as early as possible in young animals [11]. In this study, the surgical treatment was performed when a dog is a 9-month old that might cause the marked persistent urinary incontinence lead to the intermittent urinary tract infection. Further administration of a drug such as phenylpropanolamine is use to increase urethral sphincter tone and necessary to help the infection. In conclusion, this procedure was safe and provided a good prognosis and could prevent the recurrent of urinary tract infection. This study suggested that surgical repair could be used as a potential treatment of congenital ectopic ureter in dogs.

#### ACKNOWLEDGMENTS

The authors are grateful to Kasetsart Veterinary Teaching Hospital, Kamphaeng Saen for providing the necessary facilities.

**Conflict of interest:** The authors declare that there is no conflict of interest.

#### **Author's Contribution**

All the authors contributed for the manuscript. Manaporn Kosornsri, Warattha Boontuboon and Ratikorn Bootcha prepared and interpreted the results and Soontaree Petchdee drafted, critical revised and approved a manuscript.

#### **REFERENCES**

- Berent AC, Mayhew PD, Porat-Mosenco, Y. Use of cystoscopic-guided laser ablation for treatment of intramural ureteral ectopia in male dogs: four cases (2006-2007). Journal of American Veterinary Medical Association. 2008; 232: 1026-1034.
- 2. Dean PW, Constantinescu GM. Canine ectopic ureter. Compendium on Continuing Education for the Practicing Veterinarian, 1988; 10:146–157.
- Silverman S, Long CD. Diagnosis of urinary incontinence and abnormal urination in dogs and cats. Veterinary Clinics of North America: Small Animal Practice. 2000; 30: 427–447.
- 4. Lautzenhiser SJ, Bjorling DE. Urinary incontinence in a dog with an ectopic ureterocele. Journal of the American Animal Hospital Association. 2002; 38: 29–32.
- 5. McLaughlin R, Miller CW. Urinary incontinence after surgical repair of ureteral ectopia in dogs. Veterinary Surgery. 1991; 20:100-103.
- Mayhew PD, Lee KC, Gregory SP. Comparison of two surgical techniques for management of intramural ureteral ectopia in dogs: 36 cases (1994-2004). Journal of American Veterinary Medical Association. 2006; 229: 389-393.
- McLoughlin MA, Chew DJ. Diagnosis and surgical management of ectopic ureters. Clinical Techniques in Small Animal Practice. 2000; 15: 17-24.
- Smith AL, Radlinsky MG, Rawlings CA. Cystoscopic Diagnosis And Treatment Of Ectopic Ureters In Female Dogs: 16 Cases (2005-2008)". J Am Vet Med Assoc. 2010; 237(2):191-195.
- 9. Newman M, Landon B. Surgical treatment of a duplicated and ectopic ureter in a dog. J Small Anim Pract. 2014 Sep;55(9):475-478.
- 10. Fossum TW. Small Animal Surgery E-Book. Elsevier Health Sciences, 2018; 663-665.
- 11. Novellas R, Stone J, Pratschke K, Hammond G. Duplicated ectopic ureter in a nine-year-old Labrador. J Small Anim Pract. 2013 Jul;54(7):386-389.