DOI: http://dx.doi.org/10.31782/IJCRR.2021.131601



Bizygomatic Distance and Maxillary Sinus Dimensions as Predictors for Sex Determination: A Morphometric Analysis using Cone Beam Computed Tomography

Aishwarya R,¹ Patil K,² Mahima VG,³ Jaishankar HP,⁴ CJ Sanjay,⁴ Nagabhushana D⁴

Postgraduate Student, Department of Oral Medicine and Radiology, JSS Dental College and Hospital, JSS Academy of Higher Education and Research, Mysore - 570 015, India; Professor and HOD, Department of Oral Medicine and Radiology, JSS Dental College and Hospital, JSS Academy of Higher Education and Research, Mysore - 570 015, India; Professor, Department of Oral Medicine and Radiology, JSS Dental College and Hospital, JSS Academy of Higher Education and Research, Mysore - 570 015, India; Reader, Department of Oral Medicine and Radiology, JSS Dental College and Hospital, JSS Academy of Higher Education and Research, Mysore - 570 015, India.

ABSTRACT

Introduction: Many researchers have described the progression of genetically based differences in personality among sex groups and components of the genetics of individual differences in their masculinity and femininity within each sex group. This has made the basis, for both legal and humanitarian purposes.

Aims and objectives: The study was aimed to measure, compare and distinguish the sexual dimorphism in the bizygomatic distance and dimensions of maxillary sinuses on Cone Beam Computed Tomography (CBCT) images and to evaluate their reliability in sex determination that might serve as evidence in forensics.

Methodology: Bilateral maxillary sinus CBCT images were obtained for 30 patients, 15 males and 15 females. Bizygomatic distance and maxillary sinus dimensions such as length, height, width, area, perimeter and volume were measured and evaluated. The data obtained was then subjected to descriptive statistical analysis followed by an Independent t-test and One-way ANOVA test to arrive at the results.

Results: Comparison between CBCT images of male and female groups showed statistically significant differences in bizygomatic distance and means of both the right and left maxillary sinus length, height, area, volume and left perimeter with P<0.05. However, the male group also showed higher values for right and left side width, right perimeter and its mean perimeter but they were not statistically significant with P>0.05.

Conclusion: Sex determination with few linear measurements of bizygomatic distance and maxillary sinus dimensions was possible among the study population. It was found that males had wider bizygomatic distance and larger sized maxillary sinus when compared to females. Hence this study positively recommends the use of bizygomatic distance and maxillary sinus dimensions for sex determination in the field of forensics.

Key Words: Bizygomatic distance, Cone Beam Computed Tomography, Maxillary sinus, Sex determination, Forensic Odontology, Zygomatic arch

INTRODUCTION

The evolution of human life began millions of years ago, probably when some ape-like creatures began to walk habitually on two legs. Eventually, by the end of most of the millennium, the perspective of minds as an empty slate was rigorously disconfirmed by temperament and behaviour genetics research. Many researchers have described the

progression of genetically based differences in personality among sex groups and components of the genetics of individual differences in their masculinity and femininity within each sex group.² This has made the basis, for both legal and humanitarian purposes. The establishment of one's individuality is important for unknown deceased persons in homicide, accident, suicide, mass disasters and for culprits those who are hiding their identity. ^{3,4}

Corresponding Author:

Dr. Patil Karthikeya, MDS, Professor and HOD, Department of Oral Medicine and Radiology, JSS Dental College and Hospital, JSS Academy of Higher Education and Research, Mysore - 570 015; Facsimile numbers - 0821-2548352; Phone: +91 94498 22498; Email: dr.karthikeyapatil@jssuni.edu.in

ISSN: 2231-2196 (Print) ISSN: 0975-5241 (Online)

Received: 12.02.2021 Revised: 03.04.2021 Accepted: 14.05.2021 Published: 30.08.2021

As there are tremendous advancements in the field of science, medicine and technology natural catastrophes, misdeeds and unfortunate events persist to date. In such instances, there is a need to collect all possible information to identify the victim. Many features differentiate the sex groups, among which the skeletal structures play a major role as they are strongest and are often the sole remnants of a fossil. Presently identifying these executioners has become slightly trouble-free as a result of evolution in various fields of forensics. 6

This ideology could be implicated in radiological identification as no two radiographs are alike. Many studies have shown that the skeletal remains especially the pelvis and skull bones show the greatest sexual dimorphism of around 98%. Skull consists of bones, teeth and air-filled spaces.

Air-filled spaces present within bones surrounding the nasal cavities are known as paranasal sinuses. Paranasal sinuses include frontal, ethmoidal, sphenoidal and maxillary sinus. All of these show minor changes among the sex groups radiographically. Among the paranasal sinuses, maxillary sinuses are the first to undergo development and are the largest occupying the maxillary bone bilaterally. It is been reported in few studies that maxillary sinus and zygomatic bone will remain intact even though skull and other different bones are badly disfigured among victims. Both maxillary sinuses and bizygomatic arches show the greatest sexual dimorphism. Maxillary sinus often tends to appear towards the end of the second embryonic month and forms completely by 18 to 20 years of age. 9

Earlier two-dimensional imaging modality was used for study purposes. Recently, Cone Beam Computed Tomography (CBCT), is being used as the standard imaging modality for visualizing both soft tissues and skeletal structures in multiple views with thin sections and is widely accepted because of its accuracy in three-dimensional imaging, high-quality tissue contrast, better resolution by eliminating overlapping of adjacent structures and also because of its low cost. It can produce images with significantly less radiation exposure.¹⁰

Worldwide in few studies, it has been proven that the bizygomatic distance and maxillary sinus dimensions help in sex determination. The bizygomatic distance and all the dimensions of maxillary sinuses are well appreciated in the CBCT images, which varies from one individual to another. This study was undertaken to ascertain if any sexual dimorphism exists in the bizygomatic distance and maxillary sinus dimensions.¹¹

MATERIALS AND METHOD

The study was a prospective observational study conducted on 30 healthy subjects of age group 20 - 60 years selected by simple purposive sampling for whom CBCT had been advised for assessment/treatment of any or dentofacial conditions without any developmental defects or trauma to the head and neck region with no evidence of midfacial fracture, for which ethical clearance was obtained from institutional ethical committee No- 27/2018.

Eligibility criteria:

Inclusion criteria:

- Subjects with the full complement of completely erupted maxillary teeth with or without the third molars.
- Ideal CBCT images with optimum diagnostic quality, clearly showing the maxillae including maxillary sinuses.

Exclusion criteria:

- Subjects with malocclusion and have undergone orthodontic treatment.
- Radiographic evidence of the developmental anomalies, pathology and malunion of fractures affecting the bones of the maxillofacial region and/artefacts.

Method

The clinical examination was carried out after obtaining the written consent from the selected cases and the clinical findings were recorded in individual proforma specially designed for the study. Individuals satisfying the eligibility criteria were subjected to CBCT examination at fixed operating parameters based on the built of the subject by adopting requisite radiation protection measures. Linear measurements were performed on axial and coronal sections for both rights and left maxillary sinuses using Planmeca Romexis 5.3 (3D Software). (Figure 1) (Figure 2) (Figure 3) (Figure 4)

Each of these measurements was made twice by the same observer at 15 days interval and the average was considered to avoid intra examiner variability. With the help of these measurement's other parameters like area, perimeter and volume were calculated using the following formulae.

"Area = Length x Width (cm²)
Perimeter = 2 x Length + 2 x Width (cm)
Volume = Length x Width x Height x ½ (cm³)"

(1) Bizygomatic distance

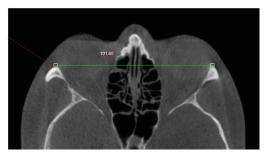

Figure 1: Bizygomatic distance.

The bizygomatic width: Maximum distance between the most prominent points on both right side and left side zygomatic arches on axial sections.

(2) Maxillary sinus dimensions

(a) Length of the maxillary sinus

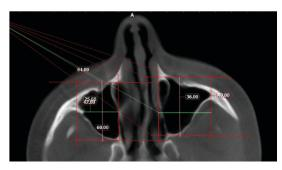

Figure a: Length of the maxillary sinus.

The length of the maxillary sinus: Longest anteroposterior distance from the point most anteriorly to the point most posteriorly on axial sections.

(b) Height of the maxillary sinus

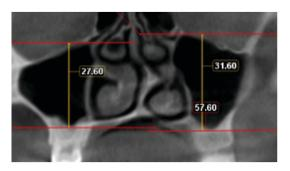

Figure b: Height of the maxillary sinus.

The height of the maxillary sinus: Longest distance from the point most inferiorly on the sinus floor to the point most superiorly on the sinus roof in the coronal sections.

(c) Width of the maxillary sinus

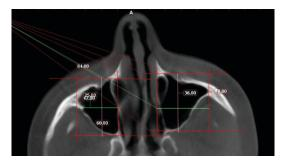

Figure c: Width of the maxillary sinus.

The width of the maxillary sinus: Longest distance perpendicularly from the medial wall of the maxillary sinus to the outermost point on the lateral wall of the lateral process on axial sections.

All the obtained data were tabulated and analysed statistically and compared between the right and the left maxillary sinuses of the same individual and between the sex groups respectively using SPSS software version 22.0. The data was then subjected to descriptive statistics, Independent t-test and One-way ANOVA test to arrive at the results.

RESULTS

Of the 30 subjects, 15 (50%) were females and 15 (50%) were males. Each age group comprised of 05 (25%) males and 05 (25%) females with a mean age of 43.1333 for males and 41.8667 for females with the Std. Deviation 14.53993 for males and 13.64795 for females.

On comparing the mean value of BIZYGOMATIC DISTANCE among 15 males and 15 females, a significant difference was noted with males depicting comparatively higher values than females, which was statistically significant. This was further confirmed by an independent sample t-test. (Table 1).

Table 1: Comparison of the bizygomatic distance between males and females group.

Study parameters	Sex	n	Mean	Std deviation	SE of Mean	Mean difference	t	p - Value
	Males	15	97.0693	4.89452	1.26376	6.00.000		
Bizygomatic distance	Females	15	90.7153	3.92981	1.01467	6.35400	3.921	0.001

The right and left maxillary sinus parameters were measured and compared between males and females. (Table 2)

Table 2: Comparison of all the parameters of Right and Left Maxillary Sinus among males and females group.

Parameter	Sex	n	Mean	Standard Deviation	p-Value	Parameter	Sex	n	Mean	Standard Deviation	p- Value
RIGHT MAXILLARY SINUS LEFT MAXILLARY SINUS							US				
Length (cm)	Male	15	40.5733	4.02341	0.005	Length (cm)	Male	15	40.8433	3.83749	
											0.001
	Female	15	36.9613	2.13639			Female	15	36.2400	2.80734	
Height (cm)	Male	15	36.5467	5.28851	0.015	Height (cm)	Male	15	37.6680	6.47957	
											0.005
	Female	15	31.8673	4.53255			Female	15	31.3067	4.90939	
Width (cm)	Male	15	30.5887	5.06908	0.180	Width (cm)	Male	15	30.4133	5.12722	(-
	г 1		0	0			г 1		0 (0	0.267
	Female	15	28.4027	3.49008			Female	15	28.5467	3.80110	
Area (cm²)	Male	15	1268.9680	303.60590	0.025	Area (cm²)	Male	15	1258.0667	302.80829	0.022
(CIII)						(CIII)					0.022
	Female	15	1054.0947	174.23805			Female	15	1024.2440	220.03236	
Perimeter	Male	15	142.3240	11.91879	0.063	Perimeter	Male	15	142.5120	17.36599	
(cm)						(cm)					0.025
	Female	15	131.7680	17.36599			Female	15	129.4133	12.64266	
Volume	Male	15	24121.4667	8791.91604	0.009	Volume	Male	15	24754.2000	9344.72665	
(cm³)						(cm³)					0.005
	Female	15	17019.8667	4412.09875			Female	15	16542.8667	4714.88974	

The difference in the mean value obtained for length, height, area, the volume between males and females was statistically significant and was non-significant for width and perimeter. (Table 3)

Table 3: Comparison of mean of all the parameters of Right and Left Maxillary Sinus together between males and females.

Parameter	Sex	n	Mean	Standard Deviation	p - Value
MAXILLARY SINUS					
Length (cm)	Male	15	40.7067	3.81510	0.001
	Female	15	36.6540	2.26035	
Height (cm)	Male	15	37.1067	5.71057	0.007
	Female	15	31.5867	4.60215	
Width (cm)	Male	15	30.5007	4.96573	0.201
	Female	15	28.4747	3.34535	
Area (cm²)	Male	15	1263.2267	297.30749	0.020
	Female	15	1039.0360	186.99849	
Perimeter (cm)	Male	15	152.7093	46.68322	0.086
	Female	15	130.6000	11.54692	
Volume (cm³)	Male	15	23069.8000	10540.30779	
	Female	15	16781.1333	4353-94799	0.042

To summarize the male group revealed statistically significant higher values than the female group for the following dimensions.

- Bizygomatic distance
- Maxillary Sinus dimensions –
 Length Right side and Left side & Mean length,
 Height Right side and Left side & Mean height,
 Area Right side and Left side & Mean area,
 Volume Right side and Left side & Mean volume,
 Perimeter Left side"

The following parameters revealed no significant difference statistically between both the sex groups.

"Maxillary Sinus dimensions –
 Width – Right and left side & Mean width,
 Perimeter – Right side & Mean perimeter"

DISCUSSION

From ancient times it is believed that "everybody is unique" in their way. This uniqueness helps in an individual's identity where identification of an individual becomes difficult. During the due course, forensic science has progressed enormously. In the field of forensic sciences, identity is defined as the recognition of the individuality of a person, alive or dead. An individual can be identified based on age, sex, ethnicity, and appearance which includes weight, height, skin, cornea, hair colour, face contour etc.⁶

Sex determination is considered to be the classic procedure in the field of forensics as they form a major inceptive step in pragmatic identification of the dead person and building a post-mortem profile which aids in narrowing down the prediction of an unknown cadaver towards a correct probability.^{12,13}

According to many works of literature, it has been stated that the precision rate of sex determination from the skeleton is $100\%^{12,13}$ because it anatomically withstands heavy injuries. All the structures of the craniofacial region have their advantages of being composed greatly of the hard tissues, that are comparatively non-breakable, due to which the probability of getting intact maxillary sinus and zygomatic complex without deformity is high. This can be worth using for sex determination.

Hence the present study was framed based on the above background to determine the reliability of the bizygomatic distance and maxillary sinus dimensions as a method for sex determination using Cone Beam Computed Tomographic (CBCT) images of 30 subjects, comprised of 15 males and 15 females.

A study by Akhiland Chaurasia¹⁴ evaluated sexual dimorphism in the bizygomatic distance and paranasal sinus of 202 subjects using CBCT images. No significant difference was

obtained between both the males and females for paranasal sinuses parameters. It was found that the bizygomatic distance was significantly higher in males than in females with a statistical significance of 0.01.

A study conducted by Jehan M et. al., ¹⁵ in 2014 on the Sexual Dimorphism of Bizygomatic distance and the Maxillary sinus using CT images and a study by Vidya C.S et.al., ¹⁶ on the anthropometric predictors for the sexual dimorphism of skulls of the South Indian population, has been proved that sexual dimorphism exists in the bizygomatic distance. In our study, measurements were made on CBCT images for its advantages over other imaging techniques. Results obtained are consistent with these studies and showed significant sexual dimorphism in the bizygomatic distance with statistical significancep<0.05.

A study conducted by Uthman et. al.,⁸ found that males had the maximum values for the length of the right side and the left side maxillary sinus which was of statistically significant greater value than that of the females with p<0.005. In our study, we found similar results for males, where the length of the right maxillary sinus was 40.5733mm and in females was 36.9613mm, length of the left maxillary sinus in males was 40.8433mm and in females was 36.2400mm, mean of right and left side length in males was 40.7067mm and females was 36.6540mm which proved to be significant statistically p< 0.05.

Amin MF and Hassan EI¹⁷ concluded from their study that the height of the maxillary sinus was one of the most reliable predictors for sex with a predictive accuracy rate being 70.8% among males and 62.5% among females accordingly. In our study too, the right height left height and mean of both right and left height showed significant differences statistically among males and females with p<0.05. The males had higher measurements for maxillary sinus height compared to females.

Baweja et. al., ¹⁸ estimated the average width of the maxillary sinus for males as 21.8 ± 3.4 mm and for females as 21.6 ± 3.7 mm. Similarly, another study by Teke HY et. al., ¹³ determined the approximate sinus width in males as 27.04 ± 5.49 mm and in females as 24.36 ± 3.795 mm. Indistinguishable results were obtained in our study with the mean width of the sinus in males was 30.5007 mm and in females, it was 28.4747 mm which was statistically nonsignificant with p > 0.05.

Azhar A et. al.,¹¹ carried out a discriminating analysis on the measurements of the maxillary sinus which showed that the maxillary sinus width of the left side had an accuracy of 61.3% and was considered to be the best discriminating parameter. A study by Ayushee et.al.,¹⁰ also showed similar results where the left maxillary sinus width was the best parameter to determine sex with an accuracy rate of 60%.

Comparable results were obtained in our study with the mean width of the sinus in males as 30.5007 mm and in females as 28.4747 mm, however, which was statistically nonsignificant with p> 0.05.

Our study was aimed to determine whether the bizygomatic distance and both right and left maxillary sinuses together of an individual serve as sex predictors as a whole. The measurements of the right and left sides along with their mean values were considered for the determination of sex in this study statistically.

The study by SaccucciM et. al.,¹² for determination of sex using maxillary sinus volume on CBCT images did not show any statistical difference between males and females. Hence, they stated that the maxillary sinus volume could not be utilized to perceive the sexual difference in an individual's identification.

In contrast, our study results showed a statistically significant difference in the sinus volume. The volume of the right side in males was 24121.466cm³ and females were 17019.8667 cm³, sinus volume of the left side in males was 24754.20 cm³, and in females was 16542.86 cm³ and mean volume of both right and left sinus among males was 23069.80 cm³ and females was 16781.13 cm³ which was significant with p< 0.05. Further studies are recommended with a bigger sample size that may throw better light on this parameter. This can be attributed to socioeconomic, ethnic and racial differences.

Another study by Jehan et. al., ¹⁹ proved that altogether average dimensions of each variable were statistically greater among males 9.55±0.41cm when compared with females 9.26±0.52cm which was statistically significant. Similarly, we found that parameters of maxillary sinus such as right length, left length, mean of right and left length, right height, left height, mean of right and left height, right area, left the area and mean of right and left the area, right volume, left volume, mean of right and left volume and left perimeter were higher in males compared to females and were statistically significant with p-value < 0.05.

In the current study, we primarily aimed to determine if maxillary sinus dimensions were a good predictor of sex. Once this was substantiated, further studies could be undertaken for the sides which would be more accurate. This study suggests that in males the overall maxillary sinus measurements are larger than in females.

Hence, the differences in a few of the study results obtained for sex determination with bizygomatic distance including dimensions of the maxillary sinus may be attributed to the combination of various factors like sample size, the difference in ethnic groups and racial groups, variations in stature of body, size of skeletal components, their height and physique, environmental and genetic factors, anatomical differences of the sinus and zygomatic complex, variations in both

the osteoclastic and osteoblastic activity and the pneumatization process of the sinus.^{7,14}

CONCLUSION

Research in the field of forensics is being carried out for many ages on the living population to find out values and measurements that can be applied to the skeletal remains for various purposes. Imaging forms the indispensable key tool for sex determination in the field of forensics. Out of many, the measurements of the bizygomatic distance and the maxillary sinus are of at most important as these can be considered as stable markers and strong parts which is found intact even when the skull is badly destructed.

The results obtained in the present study revealed that the bizygomatic distance and maxillary sinus dimensions show anatomic variations between both the sex groups. Therefore, it is concluded that the linear measurements on CBCT images with significant differences among males and females can be used in forensic anthropology as an aid for the determination of sex. Hence these measurements are advocated for providing evidence in forensics, to augment the accuracy of estimation made by other means also especially when other bones of the skeleton are unavailable. Further, these can fortify the claim made regarding sex determination based on other methods.

LIMITATION

As this was a time-bound study best possible sample size was considered. A larger sample size needs to be considered to substantiate our findings. Further studies are recommended with the larger sample size including various ethnic and racial groups and for the generation of sex determination equation to the particular population.

ACKNOWLEDGEMENT

The authors acknowledge the contributions of the authors, journal editors and publishers of the journals and books from where the literature for this article has been reviewed and discussed.

Conflict of interest: NIL

Source of funding: NIL

Individual Authors Contribution

Dr R Aishwarya – Carrying out the research

Dr Patil Karthikeya – Concept and Study design

Dr VG Mahima - Concept and Study design

Dr HP Jaishankar – Measurements and Interpretation

Dr CJ Sanjay – Measurements and Interpretation

Dr D Nagabhushana – Data analysis and Manuscript editing

REFERENCES

- 1. Dr Rick Potts. Introduction to Human Evolution, National Museum of National History. Jan. 16, 2019. Page no. 1.
- Ngun TC, Ghahramani N, Sánchez FJ, Bocklandt S, Vilain E. The genetics of sex differences in brain and behaviour. Front Neuroendocrinol. 2011;32(2):227-246.
- Weisberg YJ, Deyoung CG, Hirsh JB. Gender Differences in Personality across the Ten Aspects of the Big Five. Front Psychol. 2011; 2:178.
- Maloth AK, Dorankula SP, Pasupula AP. Lip outline: A new paradigm in forensic sciences. J Forensic Dent Sci. 2016;8(3):178-9
- Sidhu R, Chandra S, Devi P, Taneja N, Sah K, Kaur N. Forensic importance of maxillary sinus in gender determination: A morphometric analysis from Western Uttar Pradesh, India. Eur J Gen Dent. 2014; 3:53-56.
- Rao NG. Textbook of Forensic Medicine and Toxicology. 2nd ed. New Delhi: Jaypee Brothers; 2010. Page no. 1-6.
- UroogeAyeesha, Patil B.A. Sexual Dimorphism of Maxillary Sinus: A Morphometric Analysis using Cone Beam Computed Tomography, Journal of Clinical and Diagnostic Research. 2017 Mar, Vol-11(3): ZC67-ZC70.
- Uthman AT, Al-Rawi NH, Al-Timimi JF. Evaluation of foramen magnum in gender determination using helical CT scanning. Dentomaxillofac Radiol 2012;41(3):197–202.
- Masri AA, Yusof A, Hassan R. A Three-dimensional computed tomography (3DCT): A study of the maxillary sinus in Malays. CJBAS. 2013;01(02):125-34.

- Tambawala S.S, Karjodkar F.R, Sansare Kanstubh, Prakash Nimish. Sexual dimorphism of the maxillary sinus using Cone Beam Computed Tomography. Egyp J Foren Sci. 2016;6:120-125
- Azhar A, Ibrahim G, Salah F. Ct scan images analysis of maxillary sinus dimensions as a forensic tool for sexual and racial detection in a sample of the Kurdish population. Eur Sear J. 2015;11(18):271-81.
- Sacchu A. Gender assessment through three-dimensional analysis of maxillary sinuses using Cone Beam Computed Tomography. European Rev Med Pharmac Sci. 2015; 19:185-193.
- 13. Teke HY, Duran S, Canturk N, Canturk G. Determination of gender by measuring the size of the maxillary sinuses in computerized tomography scans. Surg Radiol Anat 2007;29(1):9–13.
- Chaurasia A, Katheriya G. Morphometric evaluation of Bizygomatic distance and maxillary sinus width as a dimorphic tool- A CBCT study. Int J Max Imag. 2016;2(4):123-128.
- Jehan M, Bhadkaria V, Trivedi A, Sharma SK. sexual dimorphism of bizygomatic distance & maxillary sinus using CT Scan. IOSR-J Dent Med Sci 2014;13(3):91–5.
- Vidya CS, Shamasundar N, Manjunatha B, Raichurkar K. Evaluation of size and volume of the maxillary sinus to determine gender by 3D computerized tomography scan method using dry skulls of south Indian origin. Int J Cur. 2013;05(03): 97-100.
- 17. Amin MF, Hassan EI. Sex identification in Egyptian population using multidetector computed tomography of the maxillary sinus. J Forensic Leg Med. 2012;19(2):65–69.
- Baweja S, Dixit A, Baweja S. Study of age-related changes of maxillary air sinus from its anteroposterior, transverse and vertical dimensions using Computerized Tomographic (CT) scan. Int J Bri Res. 2013;04(1): 22-25.
- Jehan M, Bhadkaria V, Trivedi A, Sharma SK. sexual dimorphism of bizygomatic distance & maxillary sinus using CT Scan. IOSR-J Dent Med Sci. 2014;13(3):91–5.